Orthopaedic and Sports Injuries Services "OASIS"

Munawar Shah FRCS, FRCS Tr & Orth

Consultant Trauma & Orthopaedic Surgeon

Little Aston Spire Hospital
Little Aston Hall Dr
Sutton Coldfield, B74 3UP
01215807406
01922656972
la.oasis@live.co.uk
http://littleastonoasis.com

Arthroscopic ACJ reconstruction with Tight Rope

20 year old RHD male fell from a motor bike 3/7 seen after his fall, had Grade 3 ACJ disruption.
Fixed with Arthroscopic Tight Rope (Arthrex) Procedure.

Arthrex Tight rope

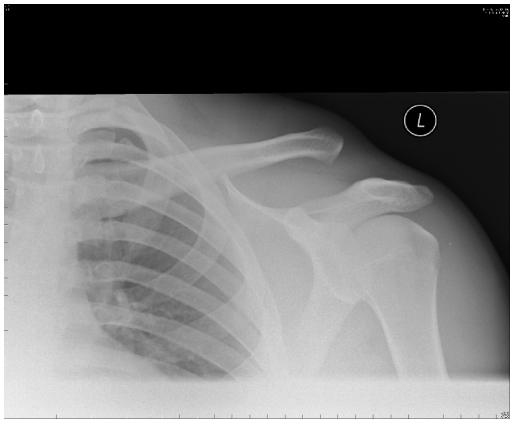

Pre Op

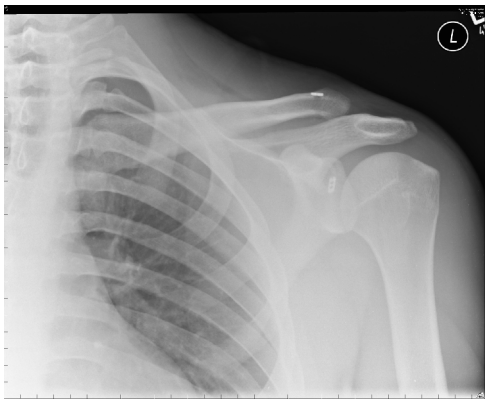

Post Op

Arthroscopic Procedure.

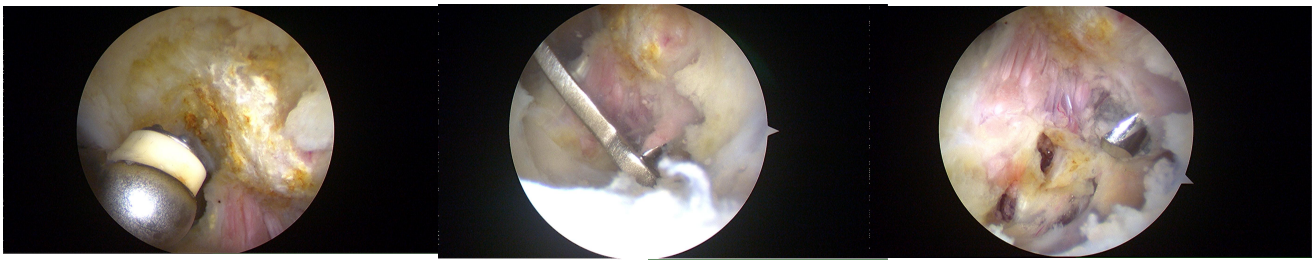

Cleaning Undersurface Of Coracoid

Jig and Guide pin

Drill appearing

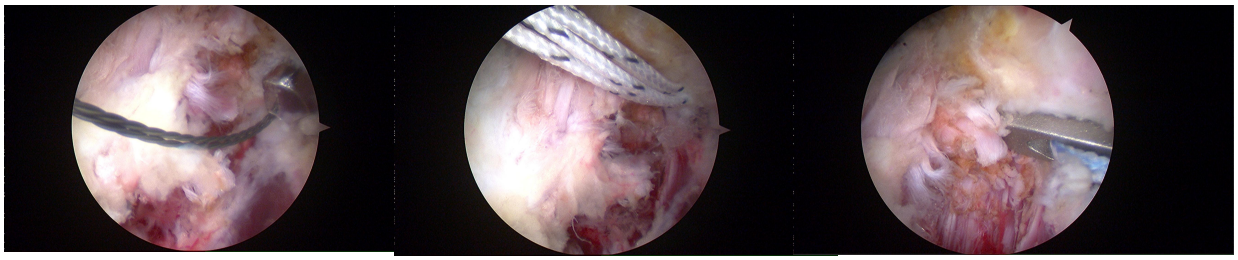

Nytnol wire

Lead suture

Button in situ

Orthopaedic and Sports Injuries Services "OASIS"

Munawar Shah FRCS, FRCS Tr & Orth

Consultant Trauma & Orthopaedic Surgeon

Little Aston Spire Hospital
Little Aston Hall Dr
Sutton Coldfield, B74 3UP
01215807406
01922656972
la.oasis@live.co.uk
http://littleastonoasis.com